

Solitary bone metastases of unknown origin

Nesrin Ugras, Ulviye Yalcınkaya, Burak Akesen, Ozkan Kanat

From Uludag University School of Medicine, Gorukle, Bursa, Turkey

Patients with a newly detected solitary bone metastasis and no history of cancer need extensive diagnostic testing. One hundred and twenty biopsy samples of patients with metastatic bone disease were referred to the authors' pathology department between June 2005 and December 2012. Thirty-three (27,5%) of these patients with a solitary metastasis of unknown origin, and without visceral metastases, were studied retrospectively. Most metastases were found in the spine (14/33 or 42.4%), or in the pelvis (7/33 or 21.2%). The lung was the most common primary site, but this is not universal in the literature. A useful flowchart for the clinician, confronted with a bone metastasis from an unknown primary site, is the following, according to the literature : history and physical examination, biochemistry with tumor markers and immunoelectrophoresis, chest radiograph, CTscan of chest and abdomen, and bone scan.

Keywords : bone ; solitary bone metastasis ; unknown origin.

INTRODUCTION

Practically all malignant neoplasms can metastasize to bone, even basal cell carcinomas and paragangliomas. Bone metastases are mostly multiple. Solitary bone metastases are rare, and they can be mistaken for primary tumors. The majority of bone metastases originates from breast, prostate, lung and kidney (3). The lung would be the most frequent primary site (19), but also the breast and the prostate have been mentioned as such (25). These statements should not be confused with the individual tendency of each tumor to metastasize : Berrettoni and Carter (3) deduced from an extensive autopsy study that this tendency was 84% for prostate cancer, 84% for breast cancer, 50% for thyroid cancer, 44% for lung cancer, and 37% for renal cancer.

MATERIALS AND METHODS

One hundred and twenty new cases with metastatic bone disease were referred to the authors' pathology department between June 2005 and December 2012; 33 (27,5%) of these were solitary bone metastases of unknown origin, without visceral metastases. They were studied retrospectively.

Uludag University Medical Faculty, Surgical Pathology Department, Bursa, Turkey.

Uludag University Medical Faculty, Medical Oncology Department, Bursa, Turkey.

E-mail : nesrin_ugras@yahoo.com

© 2014, Acta Orthopædica Belgica.

[■] Nesrin Ugras, MD.

Ulviye Yalcinkaya, MD.

Burak Akesen, MD.

Uludag University Medical Faculty, Orthopaedics and Traumatology Department, Bursa, Turkey.

Ozkan Kanat, MD.

Correspondence : Nesrin Ugras, MD, Department of Pathology, Uludag University, School of Medicine, Gorukle, Bursa 16059, Turkey.

There were 26 males (79%) and 7 females (21%). Their mean age was 64 years (range, 33-86 years). Only one patient (3%) was younger than 40 and only 3 patients (9%) were older than 80. The majority (51.1%) was in the age group 60-80.

Most patients presented with nonspecific symptoms, such as pain or weakness. Fractures were not noted. The biochemistry led only to non-specific data. The first hint came from chest or skeletal roentgenograms, computed tomography scans, or magnetic resonance imaging (MRI), based on the clinical data such as pain or spinal compression syndromes.

Needle biopsy or closed biopsy was performed. Immunohistochemistry was used according to the pathological features. This included, for instance, when an adenocarcinoma was suspected : cytokeratin 7 (CK7), cytokeratin 20 (CK20), thyroid transcription factor 1 (TTF1), CD10, CDX2, prostate-specific antigen (PSA), and "gross cystic disease fluid protein-15" as a marker for breast cancer (GCDFP 15).

RESULTS

Most metastases were found in the spine (14/33 or 42.4%, or in the pelvis (7/33 or 21.2%).

The primary site was the lung in 15 patients or 45.4%, the kidney in 6 patients or 18%, the stomach in 5 patients or 15.7%, the breast in 2 patients or 6%, the prostate in 2 patients or 6%, the urinary bladder in 2 patients or 6%, the colorectum in one patient or 3%.

Lung as primary site. The overwhelming majority, namely 13 out of 15 lung patients (86.7%) had an adenocarcinoma; 2 patients (13.3%) had a squamous cell carcinoma. All 13 patients with adenocarcinoma were males, and the spine was most fre-

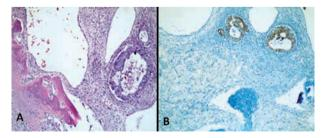

Fig. 1. – Photomicrograph of bone metastasis from lung adenocarcinoma. A : Glandular formation of neoplastic cells (H&E, \times 50). B : Tumor cells positive for TTF-1 (\times 100).

quently affected : in 7 or 53.8%. The tumor cells were immunoreactive for TTF1 (Fig. 1) and CK7. Both patients with squamous cell carcinoma were females ; the pelvis and the femur were affected, respectively. The tumor cells were immunoreactive for CK5/6.

Kidney as primary site. A clear cell carcinoma was responsible in all 6 cases : 4 males and 2 females. The metastases were located in 3 areas : 4 (66.6%) in the lower extremities (pelvis, femur, tibia), one (16.7%) in the humerus, and one (16.7%) in the spine. The tumor cells were positive for CD10 (Fig. 2).

Stomach as primary site. All 5 patients, 4 males and one female, had a signet-ring cell adenocarcinoma. Were affected : the spine in 3 (60%), the pelvis in one (20%), and a rib in one (20%) patient. The tumor cells showed a strong positive reaction for CK7 ; not for CK20 and CDX2 (Fig. 3).

Breast as primary site. Both patients had an invasive ductal carcinoma, which had metastasized to the spine and to the femur, respectively. The tumor cells reacted to GCDFP15, and the estrogen receptors were positive ; CK7, CK20 and CA125 had no effect.

Prostate as primary site. An adenocarcinoma was diagnosed in both cases : Gleason score 5 + 4. The humerus and the pelvis were affected. The tumor cells were positive for CK7, CK20, high molecular weight cytokeratin, and PSA.

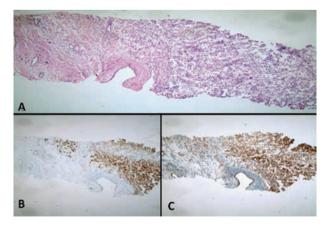

Fig. 2. – Photomicrograph of bone metastatis from clear cell carcinoma. A : nests of cells with vesicular chromatin and abundant clear cytoplasm (H&E, \times 50). B : strong CD10 staining (\times 100). C : strong Vimentin staining (\times 100).

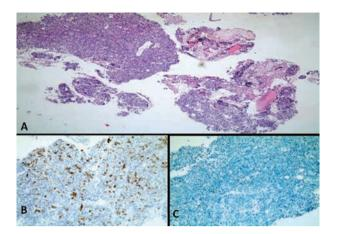

Fig. 3. – Metastatic gastric signet-ring cell carcinoma. A : H&E, \times 50.L B : positive CK7 expression (\times 100). C : negative CK20 expression (\times 100).

Urinary bladder as primary site. Both male patients had an urothelial carcinoma. Solitary metastasis to rib and tibia, respectively.

Colorectum. A single male had an adenocarcinoma with typical signet-ring cells. It metastasized to the spine. The tumor cells were positive for CK20 and CDX2, and negative for CK7, PSA, and high molecular weight cytokeratin (Fig. 4).

The survival period from the time of diagnosis until death or to the last control was available in 21 of the 33 patients. The median survival period was 8.7 months (range, 2-23). The survival rate dropped rapidly, with only 23.8% of patients alive at 6 months and only 9.5% alive at 12 months. Adenocarcinoma of the lung had the worst prognosis.

DISCUSSION

This retrospective study was restricted to patients who had a solitary bone metastasis as the only manifestation of an undetected primary tumor. They constituted 27,5% of a group of 120 patients with bone metastases of unknown origin. Most solitary bone neoplasms are secondary or metastatic rather than primary : the ratio is 17/1 to 25/1 (18). Bone metastases are rarely silent : they are mostly associated with severe bone pain. Most cancer patients do not die from the primary tumor, but rather from their visceral metastases. There is controversy

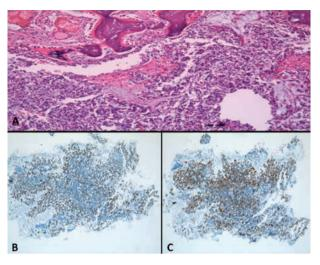

Fig. 4. – Microscopic appearance of metastatic colon adenocarcinoma : A : signet-ring cell component (H&E, \times 50). B : CK20 immunoreactivity in metastatic epithelial cells (\times 100). C : strong CDX2 staining (\times 100).

about the most frequent occult primary cancer: lung, breast and prostate have been mentioned (19,25). Of course, also the type of tumor plays a role: Nystrom *et al* (24) found a completely different spectrum in 266 patients with metastatic nonsquamous carcinoma of unknown origin: the most frequent primary site was the pancreas (20%).

Lung as the primary site. Jaukovic et al (12) found that 57 (57%) of their 100 patients with lung cancer had a positive bone scintigram, which stresses the tendency of lung cancer to metastasize to the skeleton; only 6 of these 57 patients had a solitary metastasis. Tsuya et al (30) reported a rate of 30.4% skeletal metastases in 259 patients with non-small cell lung cancer.

Kidney as the primary site. Shvarts *et al* (27) noted bone metastases in 14% of their 1357 patients with renal cell carcinoma ; a "T1-T4 ECOG greater than 0 disease" was an important predictor of bone metastases. According to Brinkmann *et al* (6) the average survival of renal cell carcinoma patients was 24 months, after immunochemotherapy and radiation. Hoffmann *et al* (9) reported that clear cell renal cell carcinoma is more likely to metastasize to the lungs, while chromophobe renal cell carcinoma is more likely to metastasize to the liver.

Stomach as the primary site. Bone metastases from gastric cancer are uncommon (1), with an inci-

dence of only 13.4% in autopsy specimens (21). The mechanism of bone metastasis in gastric carcinoma has been investigated by several authors. Lehnert et al (17) suggested that the high percentage of bloodborne metastases in recurrent early gastric cancer may be related to the rich vascularity of the gastric mucosa. Batson (2) felt that metastasis to the spine from the stomach may occur through the paravertebral venous plexus because the intraabdominal pressure is raised. Several studies have demonstrated the prognostic significance of histopathologic subtypes (for instance signet-ring cell carcinoma) in gastric carcinomas (20,29). Kobayashi et al (15), for instance, reported that the depressed-type signetring cell carcinoma constitutes a risk factor for bone metastasis from early gastric cancer. In the current study all 5 cases had signet-ring cell carcinoma of the stomach

Breast as the primary site. Worldwide, breast cancer is the most common type of cancer in women. Bone is the commonest site to which breast cancer metastasizes (8). The skeleton is also the most common site of first distant relapse in breast cancer (4). The mechanisms responsible for tumor growth in bone are complex and involve tumor stimulation of the osteoclasts and the osteoblasts, as well as the response of the bone microenvironment (7). Borst et al (5) reported that the metastatic patterns of lobular and ductal carcinoma of the breast are different: in lobular carcinoma metastases to the gastrointestinal system, the gynecologic organs and the peritoneum-retroperitoneum are markedly more prevalent. In their series of 2605 breast tumors, lobular carcinoma accounted for 14% and ductal carcinoma for 86%. Also in the current study both solitary breast metastases were of the more common ductal subtype.

Prostate as the primary site. Prostate cancer has a great tendency to metastasize to the skeleton : an 84% chance according to an autopsy study by Berrettoni and Carter (3). Bone metastasis is a hallmark of advanced prostate cancer. The tumour spreads via the venous plexus, especially to the pelvis and to the lumbar spine.

Urinary bladder as the primary site. Urinary bladder cancer is the second most frequent cancer of the genitourinary tract, after kidney cancer.

Urothelial carcinoma of the bladder is the commonest histologic type ; it metastasizes to lymph nodes, liver, lung, bone, and adrenal gland (16). Taher *et al.* (28) reported that in muscle-invasive bladder cancer the cumulative 3-year incidence of bone metastases in the non-metastatic patients after treatment mounted to 19.4 + - 4.4%. The authors found that the urinary bladder accounted for 6% of the solitary bone metastases, exactly like the breast and the prostate.

Colorectum as the primary site. Cancer of the colorectum is one of the most frequently diagnosed malignancies in both men and women. Colon adenocarcinomas often metastasize to regional lymph nodes and then hematogenously to liver and lungs, late in the course of the disease (26). Katoh *et al* (14) detected bone metastases from colorectal cancer in 28 out of 118 autopsies (23.7%) in patients with primary colorectal cancer, treated either surgically or conservatively. Kanthan *et al* (13) reported that solitary skeletal metastases from a primary colon carcinoma are rare, with an incidence of 1.1%. As to the various subtypes of colorectal cancer (mucinous, ring-cell, adenocarcinoma): the signet-ring cell subtype has a worse outcome (23).

Flowchart for the clinician

History and physical examination, biochemistry with tumor markers and immunoelectrophoresis, chest radiograph, CT-scan of chest and abdomen, and bone scan constitute an ideal algorithm, according to Katagiri (19).

Weakness

The authors did not use bone scintigraphy. This would probably have revealed more bone metastases, so that certain metastases could no longer be considered as solitary.

REFERENCES

1. Anagnostopoulos G, Sakorafas GH, Kostopoulos P *et al.* Early (mucosal) gastric cancer with synchronous osteosclerotic bone metastases : a case report. *Eur J Cancer Care* 2010 ; 19 : 554-557.

- **2. Batson OV.** The function of the vertebral veins and their role in the spread of metastases. *Clin Orthop Relat Res* 1995; 312: 4-9.
- **3. Berrettoni BA, Carter JR.** Mechanisms of cancer metastasis to bone. *J Bone Joint Surg* 1986; 68-A : 308-312.
- **4. Body JJ.** Metastatic bone disease : clinical and therapeutic aspects. *Bone* 1992 ; 13 Suppl 1 : S57-S62.
- **5. Borst MJ, Ingold JA.** Metastatic patterns of invasive lobular versus ductal carcinoma of the breast. *Surgery* 1993 ; 114 : 637-641.
- Brinkmann OA, Bruns F, Gosheger G, Micke O, Hertle L. Treatment of bone metastasis and local recurrence from renal cell carcinoma with immunochemotherapy and radiation. *World J Urol* 2005; 23: 185-190.
- 7. Guise TA, Mohammad KS, Clines G *et al.* Basic mechanisms responsible for osteolytic and osteoblastic bone metastases. *Clin Cancer Res* 2006; 12: 6213-6216.
- 8. Hamaoka T, Madewell JE, Podoloff DA, Hortobagyi GN, Ueno NT. Bone imaging in metastatic breast cancer. *J Clin Oncol* 2004 ; 22 : 2942–2953.
- Hoffmann NE, Gillett MD, Cheville JC et al. Differences in organ system of distant metastasis by renal cell carcinoma subtype. J Urol 2008; 179: 474-477.
- Jacobsen S, Stephensen SL, Paaske BP, Lie PG, Lausten GS. Skeletal metastases of unknown origin : a retrospective analysis of 29 cases. *Acta Orthop Belg* 1997 ; 63 : 15-22.
- 11. Jacofsky DJ, Frassica DA, Frassica FJ. Metastatic disease to bone. *Hosp Physician* 2004 ; 39 : 21-28.
- **12. Jaukovic L, Ajdinovic B, Jankovic Z, Dugonjic S**. Incidence and imaging characteristics of skeletal metastases detected by bone scintigraphy in lung cancer patients. *Vojnosanit Pregl* 2006; 63 : 1001-1005.
- Kanthan R, Loewy J, Kanthan SC. Skeletal metastases in colorectal carcinomas : a Saskatchewan profile. *Dis Colon Rectum* 1999; 42 : 1592-1597.
- Katoh M, Unakami M, Hara M, Fukuchi S. Bone metastasis from colorectal cancer in autopsy cases. J Gastroenterol 1995; 30: 615-618.
- **15. Kobayashi M, Okabayashi T, Sano T, Araki K.** Metastatic bone cancer as a recurrence of early gastric cancer - characteristics and possible mechanisms. *World J Gastroenterol* 2005; 11: 5587-5591.
- 16. Konety BR, Caroll PR. Urothelial carcinoma : cancers of the bladder, ureter, and renal pelvis. In : Tanagho EA, McAninch JW (eds). *Smith's General Urology*. McGraw-Hill, San Francisco, 2008 : pp 308-328.
- Lehnert T, Erlandson RA, Decosse JJ. Lymph and blood capillaries of the human gastric mucosa. A morphologic basis for metastasis in early gastric carcinoma. *Gastroenterology* 1985 : 89 : 939-950.

- 18. Lote K, Walloe A, Bjersand A. Bone metastasis. Acta Radiol 1986; 25: 277-332.
- Maillefert JF, Tavernier C, Tebib J. Determining the site of the primary cancer in patients with skeletal metastasis of unknown origin : A retrospective study. *Cancer* 2000; 88: 1759-1761.
- 20. Mizoshita T, Tsukamoto T, Nakanishi H et al. Expression of Cdx2 and the phenotype of advanced gastric cancers : relationship with prognosis. J Cancer Res Clin Oncol 2003; 129: 727-734.
- Nishidoi H, Koga S. Clinicopathological study of gastric cancer with bone metastasis. *Gan To Kagaku Ryoho* 1987; 14: 1717-1722.
- 22. Nottebaert M, Exner GU, von Hochstetter AR, Schreiber A. Metastatic bone disease from occult carcinoma : a profile. *Int Orthop* 1989; 13 : 119-123.
- Nozue M, Oshiro Y, Kurata M et al. Treatment and prognosis in colorectal cancer patients with bone metastasis. Oncol Rep 2002; 9:109-112.
- 24. Nystrom JS, Weiner JM, Wolf RM, Bateman JR, Viola MV. Identifying the primary site in metastatic cancer of unknown origin. I : inadequacy of procedures. *JAMA* 1979 ; 241 : 381-383.
- **25. Rajarubendra N, Bolton D, Lawrentschuk N.** Diagnosis of bone metastases in urological malignancies-an update. *Urology* 2010; 76 : 782-790.
- 26. Robert ME. Inflammatory Diseases of the Small Intestine. In : Rd Odze, JR Goldblum, JM Crawford (eds). Surgical Pathology of the Gastrointestinal Tract, Liver, Biliary Tract and Pancreas. Second Edition. W. B. Saunders, Philadelphia, 2008, chapter 9.
- 27. Shvarts O, Lam JS, Kim HL *et al.* Eastern Cooperative Oncology Group performance status predicts bone metastasis in patients presenting with renal cell carcinoma implication for preoperative bone scans. *J Urol* 2004 ; 172 : 867-870.
- Taher AN, Kotb MH. Bone metastases in muscle-invasive bladder cancer. J Egypt Natl Canc Inst 2006; 18: 203-208.
- 29. Tajima Y, Shimoda T, Nakanishi Y et al. Association of gastric and intestinal phenotypic marker expression of gastric carcinomas with tumor thymidylate synthase expression and response to postoperative chemotherapy with 5-fluorouracil. J Cancer Res Clin Oncol 2003; 129: 683-690.
- **30. Tsuya A, Kurata T, Tamura K, Fukuoka M.** Skeletal metastases in non-small cell lung cancer : a retrospective study. *Lung Cancer* 2007; 57 : 229-232.
- **31. Yamashita K, Ueda T, Komatsubara Y.** Breast cancer with bone-only metastases. Visceral metastases-free rate in relation to anatomic distribution of bone metastases. *Cancer* 1991; 68: 634-637.