# Carpal Tunnel Syndrome etiology update : where do we stand ?

Matthias VANHEES, Francis VAN GLABBEEK, Peter C. AMADIO

Department of Orthopedic Surgery, Mayo Clinic, Rochester, USA

**Keywords** : animal model ; etiology ; carpal tunnel syndrome ; CTS ; subsynovial connective tissue.

## **INTRODUCTION**

Carpal tunnel syndrome (CTS) is the most common entrapment neuropathy (27), leading to a substantial cost to society.

The most common finding in CTS is an increased carpal tunnel pressure (3,11,12,42). It used to be unclear whether this was due to a reduction of the size of the carpal tunnel or an increase of its content, but several authors have stated that the increase in volume is caused by a noninflammatory synovial fibrosis of the connective tissue within the carpal tunnel (20,25,26,43).

The etiology of CTS is considered idiopathic in most cases (4,5,23,39,41,44). Currently, conservative treatment consists of splinting or corticosteroid injections, and surgical release of the carpal tunnel is the treatment of choice when conservative treatment fails (15,16,33,50).

Because the etiology is unknown, the current treatments are still focused on decompressing the median nerve, rather than trying to prevent the progression of disease. Further research is necessary to fully understand the etiology, to develop new treatment strategies and to try to prevent the development of carpal tunnel syndrome.

In order to accomplish this goal, it is necessary to study both affected and normal human carpal tunnel

No benefits or funds were received in support of this study. The authors report no conflict of interests. biology, and to develop a valid animal model in which to test potential promising treatments and to compare them to the current gold standard.

## ANATOMY AND ETIOLOGY

The carpal tunnel consists of the flexor tendons and the median nerve. These structures are surrounded by the subsynovial connective tissue (SSCT), which consists of multiple layers of fibrous tissue that are interconnected by collagenous fibers (2,6,36) (Fig. 1). Guimberteau reported that blood and lymphatic vessels, which irrigate the tendons, are also present in the SSCT (14). The SSCT is surrounded by a radial and ulnar bursa (1, 5,7,10,17,18,36).

A noninflammatory synovial fibrosis of the connective tissue is the most common finding in carpal tunnel syndrome (20,25,26,43), but the reason why this fibrosis develops remains unclear.

- Matthias Vanhees<sup>1,2</sup>, MD.
- Francis Van Glabbeek<sup>2</sup>, MD, PhD.
- Peter C. Amadio<sup>1</sup>, MD.
  <sup>1</sup>Department of Orthopedic Surgery, Mayo Clinic, Rochester, USA.
  <sup>2</sup>Department of Orthopedic Surgery, Antwerp University Hospital, Edegem, Belgium.

Correspondence : Peter C. Amadio, Department of Orthopedic Surgery, Mayo Clinic, 200 1st St. SW, Rochester, MN 55905, USA. E-mail : pamadio@mayo.edu

© 2014, Acta Orthopædica Belgica.

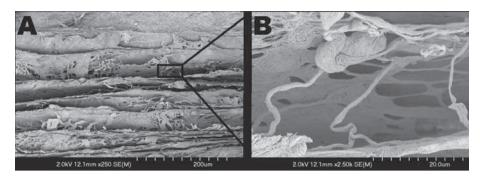

*Fig.* 1. — A. Scanning electron microscope images of the SSCT, with different SSCT layers connected by loose collagenous fibers (SEM,  $\times 250$ ); B. Focus on the interconnecting collagenous fibers (SEM,  $\times 2.50$ K).

Ettema *et al* reported that collagen type III is more present in the SSCT of patients with CTS than in individuals unaffected by CTS. Ettema et al also reported the presence of increased levels of transforming growth factor-beta receptor type 1 (TGF- $\beta$ RI) in the fibroblasts in the SSCT of patients. These two findings are consistent with an injury response, and suggest that CTS patients may have sustained some kind of injury to the SSCT (5). Oh *et al* came to the same conclusion when looking at the collagen morphology in CTS patients compared to unaffected individuals. He found that in CTS patients the collagen fibril diameter was increased, but the collagen density was decreased, with deformation of the collagen fibrils (29).

Osamura *et al* found that the shear modulus of the SSCT in CTS patients was higher and that the SSCT in CTS patients fails at lower displacements and higher loads than does the SSCT in unaffected individuals (*31*). This finding suggests that the SSCT of CTS patients is more prone to further injury, and this could lead to a vicious circle. Oh *et al* also found vascular changes in the SSCT of CTS patients in combination with decreased amounts of elastin in blood vessel walls and around blood vessels. They believed this could be explained by chronic hypoxia of the SSCT, and that these vascular changes could also lead to a further increased susceptibility to damage (*28*).

Gelberman was one of the first to study the pressure within the CT, and found an increased

interstitial pressure in CTS patients (13). Later, it was also found that injuries to the SSCT can lead to alterations in the absorptive function and in the permeability in CTS patients (32). Eventually this could contribute to the build-up of pressure within the carpal tunnel (32,40). Van Doesburg *et al* used ultrasound to evaluate the SSCT, and found that the SSCT is thicker in CTS patients compared to unaffected individuals (47).

Finally, some authors have stated that repetitive hand or wrist motion can contribute to the development of idiopathic CTS, and should be considered as a risk factor (38,51). These papers were based on epidemiologic studies, and so far no histological or biomechanical tests have been permformed on the SSCT within the CT to confirm this theory.

### ANIMAL MODEL

The development of a valid animal model of CTS is crucial to test new treatment strategies, and to compare them to the current gold standard. Once such a model is validated, it could also contribute to learning more about the etiology of CTS in humans.

Before thinking about developing an animal model for CTS, though, a species must be selected. Ettema *et al* were the first to investigate which species had an anatomy and morphology of the CT and SSCT similar to the human. They concluded that both the baboon and the rabbit would be suited

#### **RECENT DEVELOPMENTS**

As mentioned before, some authors have sug-

gested that repetitive tendon motion might contrib-

ute to the development of CTS in humans (38,51). So

far, no mechanically-induced animal model has

been validated to create sustained SSCT fibrosis.

Recently, some papers have been published investigating the mechanical properties of the SSCT. First, the mechanical response of the SSCT in a rabbit model was investigated, and it appeared that motion within the physiological tendon excursion can be sufficient to cause damage to the SSCT (24). Then, a similar setup was used to study the mechanical properties of the SSCT in human cadavers. One research article looked at the effect of tendon excursion on the SSCT. A progressive, stepwise damage occurred in the SSCT as the tendon excursion increased. Similar to the rabbit study, the damage seemed to initiate within the physiological range of tendon excursion (49). Another paper studied the effect of different tendon velocities on the SSCT. They found a lower SSCT damage threshold with higher velocities, starting at 60% of the physiological excursion (8). At low velocity, the damage initiated at 90% of the physiological excursion (49).

Finally, a rabbit model for CTS has been developed to understand a potential traumatic etiology of CTS. In this model, a one-time stretching injury to the SSCT caused sustained fibrosis to the SSCT, which is also characteristic of human CTS. Severe median nerve neuropathy was not found in this model, due to the increased rabbit carpal tunnel compliance compared to humans. This model may be useful to further understand the role of stretch injury to the SSCT on the pathogenesis of human CTS and to study new treatments.

## **FUTURE DIRECTIONS**

The first step would be to detect the people at risk. As shown in the recent human cadaver studies, people performing repetitive finger motion or those using relatively large finger excursions may be at higher risk for developing CTS, and there is some epidemiologic evidence to support this

for use as animal models, and that the rabbit would likely be the most practical (7).

In 1972, Gilliat's group was the first to setup an animal model for peripheral nerve compression. They placed a pneumatic tourniquet around the hind-limb of baboons, and studied the resulting anatomical changes (9).

Mackinnon *et al* were the first to develop a median nerve compression model. They banded a silicone tube around the median nerve in cynomologous monkeys, and observed that there was no difference between simple decompression or decompression combined with operative neurolysis after chronic compression of the nerve (21,22).

Another model was published by Diao *et al*. They placed an inflatable catheter in the carpal tunnel of New Zealand white rabbits and found a direct relationship between pressure in the carpal tunnel and median nerve dysfunction (4).

Several authors studied the effect of acute pressure elevation by injecting saline into the carpal tunnel. This model was applied in both rabbits and monkeys and has been used to study the neuro-pathology, diagnosis and treatment of CTS (19,34,37).

Lluch attempted to create a rabbit animal model for CTS by tightening the flexor retinaculum and thereby decreasing the volume of the CT. He found histological changes similar to those observed in the synovium of CTS patients (20).

These CTS models mainly focused on the compression neuropathy, but only few have been setup to create SSCT fibrosis. Rosen *et al* were the first to setup a model for carpal tunnel syndrome without the use of a foreign body to increase the pressure in the carpal tunnel. They injected 'Hydrox-polyethoxy dodecan' into the rabbit carpal tunnel. After 6 months they found extensive granulation tissue in the CT, with electrophysiologic changes similar to those in CTS (*35*). However, they did not perform a direct postoperative EMG, thus it is not clear whether the neurological changes were due to a direct neurotoxic effect of the injected substance.

Finally, a 10% dextrose solution was used to setup another chemically-induced animal model for CTS. At 12 weeks after injection into the CT, SSCT fibrosis and changes in motor latency were found consistent with those in patients with CTS (30,52,53). possibility (38,51). Another way might be to detect people at risk by some sort of genetic or epigenetic analysis. Ideally such population could be screened for SSCT thickening by some noninvasive means. Ultrasound is particularly attractive because it can assess changes in the SSCT associated with various hand and wrist movements (45-48), it is portable and therefore capable of imaging subjects in the workplace, and because the cost is far less than other imaging modalities, such as MRI.

Once detected, preventive strategies should be sought to prevent further damage to the SSCT. To do this, motion analysis or further mechanical testing of the SSCT might provide more information about the exact orientation of the connecting fibers between the different collagen layers of the SSCT.

Finally, the animal model for carpal tunnel should be further refined and validated so that new surgical or drug treatments could be tested.

#### REFERENCES

- 1. Biesalski K, Mayer L. Die physiologische Sehnenverplanzung. Berlin : Springer ; 1916.
- **2. Cobb TK, Dalley BK, Posteraro RH, Lewis RC.** The carpal tunnel as a compartment. An anatomic perspective. *Orthop Rev* 1992; 21: 451-3.
- **3.** Cobb TK, Cooney WP, An KN. Actiology of work-related carpal tunnel syndrome : the role of lumbrical muscles and tool size on carpal tunnel pressures. *Ergonomics* 1996 ; 39 : 103-7.
- **4. Diao E, Shao F, Liebenberg E, Rempel D, Lotz JC.** Carpal tunnel pressure alters median nerve function in a dose-dependent manner : a rabbit model for carpal tunnel syndrome. *J Orthop Res* 2005 ; 23 : 218-23.
- Ettema AM, Amadio PC, Zhao C, Wold LE, An KN. A histological and immunohistochemical study of the subsynovial connective tissue in idiopathic carpal tunnel syndrome. J Bone Joint Surg Am 2004; 86-A: 1458-66.
- **6. Ettema AM, Amadio PC, Zhao C** *et al.* Changes in the functional structure of the tenosynovium in idiopathic carpal tunnel syndrome : a scanning electron microscope study. *Plast Reconstr Surg* 2006 ; 118 : 1413-22.
- 7. Ettema AM, Zhao C, An KN, Amadio PC. Comparative anatomy of the subsynovial connective tissue in the carpal tunnel of the rat, rabbit, dog, baboon, and human. *Hand* (*N Y*) 2006; 1 : 78-84.
- **8. Filius A, Thoreson AR, Yang TH** *et al.* The effect of lowand high-velocity tendon excursion on the mechanical properties of human cadaver subsynovial connective tissue. *J Orthop Res* 2014 ; 32 : 123-8.

- **9. Fowler TJ, Danta G, Gilliatt RW.** Recovery of nerve conduction after a pneumatic tourniquet : observations on the hind-limb of the baboon. *J Neurol Neurosurg Psychiatry* 1972 ; 35 : 638-47.
- 10. Frohse F, Fränkel M. Die Muskeln des menschlichen Armes. Kv Bardelebens Handbuch der Anatomie des Menschen. Jena : G. Fischer ; 1908.
- 11. Gelberman RH, Hergenroeder PT, Hargens AR, Lundborg GN, Akeson WH. The carpal tunnel syndrome. A study of carpal canal pressures. J Bone Joint Surg Am 1981; 63: 380-3.
- 12. Gelberman RH, Szabo RM, Williamson RV et al. Tissue pressure threshold for peripheral nerve viability. *Clin Orthop Relat Res* 1983 : 285-91.
- **13. Gelberman RH, Szabo RM, Mortensen WW.** Carpal tunnel pressures and wrist position in patients with colles' fractures. *J Trauma* 1984 ; 24 : 747-9.
- **14. Guimberteau JC.** New ideas in hand flexor tendon surgery. The sliding system. Vascularized flexor tendon transfers. Forestier, Bordeaux, France : *Aquitaine Domaine* ; 2001.
- 15. Huisstede BM, Hoogvliet P, Randsdorp MS et al. Carpal tunnel syndrome. Part I : effectiveness of nonsurgical treatments – a systematic review. Arch Phys Med Rehabil 2010 ; 91 : 981-1004.
- 16. Huisstede BM, Randsdorp MS, Coert JH et al. Carpal tunnel syndrome. Part II : effectiveness of surgical treatments – a systematic review. Arch Phys Med Rehabil 2010 ; 91 : 1005-24.
- **17. Kanavel AB.** Infections of the hand. 7th ed. Philadelphia : *Lea & Febiger* ; 1939.
- **18. Kuhlmann JN, Guérin-Seville H, Baux S.** Les gaines séreuses carpiennes et leur vascularisation. *Bull Ass Anat* 1992; 76: 27-34.
- Lim JY, Cho SH, Han TR, Paik NJ. Dose-responsiveness of electrophysiologic change in a new model of acute carpal tunnel syndrome. *Clin Orthop Relat Res* 2004 : 120-6.
- 20. Lluch AL. Thickening of the synovium of the digital flexor tendons : cause or consequence of the carpal tunnel syndrome ? J Hand Surg Br 1992 ; 17 : 209-12.
- 21. Mackinnon SE, Dellon AL, Hudson AR, Hunter DA. A primate model for chronic nerve compression. J Reconstr Microsurg 1985; 1: 185-95.
- **22. Mackinnon SE, Dellon AL.** Evaluation of microsurgical internal neurolysis in a primate median nerve model of chronic nerve compression. *J Hand Surg Am* 1988; 13: 345-51.
- Michelsen H, Posner MA. Medical history of carpal tunnel syndrome. *Hand Clin* 2002; 18: 257-68.
- 24. Morizaki Y, Vanhees M, Thoreson AR *et al.* The response of the rabbit subsynovial connective tissue to a stress-relaxation test. *J Orthop Res* 2012; 30: 443-7.
- **25. Nakamichi K, Tachibana S.** Histology of the transverse carpal ligament and flexor tenosynovium in idiopathic carpal tunnel syndrome. *J Hand Surg Am* 1998; 23: 1015-24.

- **26. Neal NC, McManners J, Stirling GA.** Pathology of the flexor tendon sheath in the spontaneous carpal tunnel syndrome. *J Hand Surg Br* 1987; 12: 229-32.
- 27. Nordstrom DL, DeStefano F, Vierkant RA, Layde PM. Incidence of diagnosed carpal tunnel syndrome in a general population. *Epidemiology* 1998; 9: 342-5.
- **28.** Oh J, Zhao C, Amadio PC *et al.* Vascular pathologic changes in the flexor tenosynovium (subsynovial connective tissue) in idiopathic carpal tunnel syndrome. *J Orthop Res* 2004 ; 22 : 1310-5.
- 29. Oh J, Zhao C, Zobitz ME et al. Morphological changes of collagen fibrils in the subsynovial connective tissue in carpal tunnel syndrome. J Bone Joint Surg Am 2006; 88: 824-31.
- **30.** Oh S, Ettema AM, Zhao C *et al.* Dextrose-induced subsynovial connective tissue fibrosis in the rabbit carpal tunnel : A potential model to study carpal tunnel syndrome ? *Hand* (*N Y*) 2008 ; 3 : 34-40.
- **31. Osamura N, Zhao C, Zobitz ME, An KN, Amadio PC.** Evaluation of the material properties of the subsynovial connective tissue in carpal tunnel syndrome. *Clin Biomech* (*Bristol, Avon*) 2007 ; 22 : 999-1003.
- **32.** Osamura N, Zhao C, Zobitz ME, An KN, Amadio PC. Permeability of the subsynovial connective tissue in the human carpal tunnel : a cadaver study. *Clin Biomech* (*Bristol*, *Avon*) 2007 ; 22 : 524-8.
- **33. Page MJ, Massy-Westropp N, O'Connor D, Pitt V.** Splinting for carpal tunnel syndrome. *Cochrane Database Syst Rev* 2012; 7 : CD010003.
- **34. Paik NJ, Cho SH, Han TR.** Ultrasound therapy facilitates the recovery of acute pressure-induced conduction block of the median nerve in rabbits. *Muscle Nerve* 2002; 26: 356-61.
- **35.** Rosen HR, Ammer K, Mohr W *et al.* Chemically-induced chronic nerve compression in rabbits a new experimental model for the carpal tunnel syndrome. *Langenbecks Arch Chir* 1992; 377: 216-21.
- **36. Rotman MB, Donovan JP.** Practical anatomy of the carpal tunnel. *Hand Clin* 2002 ; 18 : 219-30.
- 37. Schneider RJ, Dellon AL. Median nerve evoked potential changes in an acute carpal tunnel syndrome model in Macaca mulatta. *Electroencephalogr Clin Neurophysiol* 1983; 56: 224-31.
- **38.** Shiri R, Miranda H, Heliovaara M, Viikari-Juntura E. Physical work load factors and carpal tunnel syndrome : a population-based study. *Occupational and environmental medicine* 2009 ; 66 : 368-73.
- **39. Sternbach G.** The carpal tunnel syndrome. *The Journal of emergency medicine* 1999; 17: 519-23.

- **40.** Sud V, Tucci MA, Freeland AE, Smith WT, Grinspun K. Absorptive properties of synovium harvested from the carpal tunnel. *Microsurgery* 2002 ; 22 : 316-9.
- 41. Sud V, Freeland AE. Biochemistry of carpal tunnel syndrome. *Microsurgery* 2005 ; 25 : 44-6.
- **42. Szabo RM, Chidgey LK.** Stress carpal tunnel pressures in patients with carpal tunnel syndrome and normal patients. *J Hand Surg Am* 1989 ; 14 : 624-7.
- **43.** Tucci MA, Barbieri RA, Freeland AE. Biochemical and histological analysis of the flexor tenosynovium in patients with carpal tunnel syndrome. *Biomed Sci Instrum* 1997; 33: 246-51.
- **44. Uchiyama S, Itsubo T, Nakamura K** *et al.* Current concepts of carpal tunnel syndrome : pathophysiology, treatment, and evaluation. *J Orthop Sci* 2010 ; 15 : 1-13.
- **45. van Doesburg MH, Henderson J, Mink van der Molen AB, An KN, Amadio PC.** Transverse plane tendon and median nerve motion in the carpal tunnel : ultrasound comparison of carpal tunnel syndrome patients and healthy volunteers. *PloS one* 2012 ; 7 : e37081.
- **46. van Doesburg MH, Henderson J, Yoshii Y** *et al.* Median nerve deformation in differential finger motions : ultrasonographic comparison of carpal tunnel syndrome patients and healthy controls. *J Orthop Res* 2012 ; 30 : 643-8.
- **47. van Doesburg MH, Mink van der Molen A, Henderson J** *et al.* Sonographic measurements of subsynovial connective tissue thickness in patients with carpal tunnel syndrome. *J Ultrasound Med* 2012; 31: 31-6.
- **48.** van Doesburg MH, Yoshii Y, Henderson J *et al.* Speckletracking sonographic assessment of longitudinal motion of the flexor tendon and subsynovial tissue in carpal tunnel syndrome. *J Ultrasound Med* 2012; 31: 1091-8.
- **49.** Vanhees M, Morizaki Y, Thoreson AR *et al.* The effect of displacement on the mechanical properties of human cadaver subsynovial connective tissue. *J Orthop Res* 2012 ; 30 : 1732-7.
- 50. Verdugo RJ, Salinas RA, Castillo JL, Cea JG. Surgical versus non-surgical treatment for carpal tunnel syndrome. *Cochrane Database Syst Rev* 2008 : CD001552.
- **51.** Viikari-Juntura E, Silverstein B. Role of physical load factors in carpal tunnel syndrome. *Scand J Work Environ Health* 1999; 25: 163-85.
- **52. Yoshii Y, Zhao C, Schmelzer JD** *et al.* The effects of hypertonic dextrose injection on connective tissue and nerve conduction through the rabbit carpal tunnel. *Arch Phys Med Rehabil* 2009; 90: 333-9.
- 53. Yoshii Y, Zhao C, Schmelzer JD *et al.* Effects of hypertonic dextrose injections in the rabbit carpal tunnel. *J Orthop Res* 2011; 29 : 1022-7.