

MRI following UKA : The component-bone interface

Dominik MALCHERCZYK, Jens FIGIEL, Ulrike HÄHNLEIN, Susanne FUCHS-WINKELMANN, TUrgay EFE, Thomas J. HEYSE

From University Hospital Marburg, Germany

Introduction : Loosening is one of the major longterm failure modes in unicondylar knee arthroplasty (UKA). The aim of the study is to describe and characterize implant-bone interface of femoral and tibial components after UKA by means of magnet resonance imaging (MRI).

Material and Methods : MRI tailored to reduce metallic artefact of the knee after medial UKA was performed in 10 patients as a pilot study. The component-bone interface at femoral and tibial components was evaluated by two independent investigators. They gave degree of confidence to their evaluation of each parameter on a five-point scale. Inter-observer reliability was determined.

Results : Artefacts provoked by the implants were rare. Inter-observer reliability and confidence were excellent for the femoral interface. They were lower at the tibial interface but results were still satisfactory. *Conclusion* : Tailored MRI allows reproducible analysis of the component-bone interface after UKA. It is helpful in assessment of suspected loosening after UKA.

Keywords : UKA ; MRI ; Knee ; Unicompartmental Knee Arthroplasty ; Magnet Resonance Imaging ; component-bone interface.

INTRODUCTION

Although first inaugurated in the seventies of the last century, the value of UKA in osteoarthritis (OA) of the knee is still matter of intense discussion (2,3, 7,8,17,19,20,22,27,28). Total knee arthroplasty (TKA) remains the most popular procedure in the manage-

ment of advanced OA. With appropriate patient selection survivorship at 10 years greater than 95% has been reported (1,4,21). Compared to TKA, UKA offers reduced invasiveness and morbidity as well as preservation of bone stock, less blood loss and a lower risk of infection. Presuming that both, medial and patellofemoral compartments are preserved, UKA may be a valuable alternative to total knee arthroplasty for young and active patients with unicompartmental knee pain (1,7,14,26).

Experience with UKA seems to be key for successful outcome (25). In comparison with highly specialized centers, less favorable survival rates were achieved in low-volume centers, as shown by registry data (4,15). Essential for longevity of the implant is mainly the stable fixation with a reasonable penetration of cement into the underlying bone

- Dominik Malcherczyk
- Ulrike Hähnlein, MD.
- Susanne Fuchs-Winkelmann, MD.
- Turgay Efe, MD.
- Thomas J. Heyse, MD. Department of Orthopedics and Rheumatology, University Hospital Marburg, Germany.
- Jens Figiel, MD.

Department of Radiology, University Hospital Marburg, Germany.

Correspondence : Thomas J. Heyse, University Hospital Marburg, Department of Orthopedics and Rheumatology, Baldingerstrasse, 35043 Marburg, Germany.

E-mail: heyse@med.uni-marburg.de

© 2015, Acta Orthopædica Belgica.

The costs of the MRI were covered by Smith & Nephew, Europe. The sponsor was not involved in acquisition or analysis of data. in UKA. The most common revisions are due to implant related problems, such as loosening or malposition (15,16). Tibial loosening seems to be far more common than femoral component loosening.

X-rays play a prominent role in the evaluation of UKA. Radiographs are the most important diagnostic means for the detection of component loosening, but their sensitivity is limited and exposes the patient to radiation. Bone scans are very sensitive for detection of component loosening, but are usually non-diagnostic in the first two years after implantation (6,13). Magnetic resonance imaging (MRI) is generally approved as the most important tool in evaluation of symptomatic native knees. However, because of significant metal artefact, MRI has been traditionally considered being of little diagnostic value following arthroplasty (29). Lately, MRI tailored to reduce metallic susceptibility artefact, has been proven clinically useful when added to traditional imaging techniques in evaluation of patients with painful TKA (23,29). A recent study reported on the interface between arthroplasty components and bone following TKA as an indicator for loosening and osteolysis (10).

The aim of this pilot study was to assess the reproducibility of analysis of the component-bone interface after UKA by means of MRI. It was hypothesized, that the evaluation would be reproducible in terms of intra- and inter-observer reliability.

MATERIAL AND METHODS

MRI of the knee after medial UKA was performed in 10 patients including seven women and three men with an average age of 64.6 ± 7.2 years (range 52-74 years) at index UKA (seven left, three right knees). All patients underwent UKA for degenerative joint disease to the medial compartment of the knee. MRI was done at a mean interval of 9.8 ± 2.5 months (range 7-14 months) after index procedure. The study protocol follows the principles as stated in the declaration of Helsinki. It was reviewed by the local ethics committee and approved.

All patients received the Accuris UKA system using cemented femoral Zirconium components (Smith & Nephew, Memphis, TN, USA). On the tibial side, cemented full-poly (n = 5) as well as cemented modular metal-backed components (n = 5) were applied. The

metal-backed tibial components come with a titanium/ aluminum/vanadium alloy base plate (TiAIV). The implants were positioned following the manufacturer's instructions in a minimally invasive surgical technique. For femoral preparation with the Accuris system, the alternate reamers were used instead of the range of motion reaming system.

For MRI, the patient was placed a feet first supine on the scanning table with the extremity in full extension. The MRI examinations were performed on a clinical MRI scanner (Magnetom Espree, Siemens Medical Systems, Erlangen, Germany) with a superconducting coil and field strength of 1.5T. The knee was placed in transmit-receive extremity coil (CP Extremity, Siemens Medical Systems, Erlangen, Germany). Using the perpendicular localizer views the scans were performed.

Sagittal, axial and coronal Turbo-Spinecho-Sequences were acquired with a repetition time (TR) of 7000 ms, an Echo Time (TE) of 10 ms, a flip angle of 150° , a slice thickness of 3 mm and 6 mm intersection gap, a 20 cm-field of view, a 512×384 pixel-matrix, a pixel-bandwidth of 465 kHz, a 25-echo-train-length, 400 phase encoding steps and 2 averages. Patient cohort, implants and MRI settings have been described in earlier publications that worked up a different set of scientific questions (*11,12*).

The component-bone interface of femoral and tibial components was evaluated by applying a relatively new score (10) (Table I) : "0" applied, when the interface was not evaluable due to metallic artifacts. "1" applied whenever there was no evident gap between component and underlying bone. Whenever there was a gap < 2 mm, "2" was noted. "3" applied for gaps > 2 mm and osteolyses. The reproducibility of this score was shown in a previous publication (10). The interface was separated in different quadrants following the cuts usually performed in UKA. On the femoral side it was differentiated between the anterior, middle and posterior third of the interface recording two localizations (lateral and medial) on each expanse. Thus, 6 zones were evaluated for each femoral component (Fig. 1). For the tibial component, the plateau

Table I. — A new scoring method was established to assess the interface between UKA components and bone (10).

Interface Classification	Gap at interface	
0	Artefacts	
1.	No gap	
2.	Gap < 2mm	
3.	Gap > 2 mm	

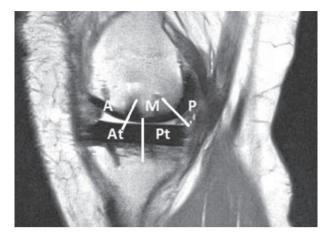

Fig. 1. — Assessment zones on the femoral and tibial components : On the femoral side it was differentiated between the anterior (A), the medial (M) and the posterior (P) surface recording two localizations (lateral and medial) on each expanse. For the tibial component, the plateau was anterior (At) and posterior (Pt) scored separately on medial and lateral sides. In total 10 interface zones were evaluated for each knee.

was anterior and posterior scored separately on medial and lateral sides equaling 4 zones. In total 10 interface zones were evaluated for each knee.

Continuous variables were shown as mean and SD. Categorical data were given in absolute figures. For analysis of data, p < 0.05 was considered as statistically sig-

nificant. After verifying equal distribution, values were analysed by student's t-test. The MRIs were evaluated by two independent investigators (T. H. and T. E.) who were blinded to the clinical information. The mean values of analysis results and confidence were used as basis for calculation of the Cohen's Kappas to determine the inter-observer reliability. Guidelines characterize Kappas over 0.75 as excellent, 0.40 to 0.75 as fair, and below 0.40 as poor. Statistical analysis was supported by using Microsoft Excel (Microsoft Corporation, Seattle, USA) and IBM SPSS Statistics 18 (PASW 18, SPSS Inc., Chicago, IL, USA).

RESULTS

All results are displayed in Table II. For almost all structures that were assessed there was excellent inter-observer reliability as expressed by Cohen's Kappas > 0.75 (Table II). Only for the metal back tibia there was only fare inter-observer reliability at an inter-observer agreement of 70 % (Table II).

At the femoral interface there were hardly problems related to artefacts resulting in high confidence levels for evaluation (Fig. 2). Artefacts were more an issue on the tibial side. Especially with metal back components, confidence levels were lower. With all-poly inlays some scattering was

Table II. — Inter-observer reliability as expressed by Cohen's Kappa, inter-observer-agreement and the level of confidence for all evaluated zones in MRI after UKA. Tibial zones were not further analysed in the all poly group as there was perfect agreement between observers. The metal back (MB) group was sub analysed for the two medial and lateral zones to have a sufficient number for Cohen's Kappa statistics.

Structure		Cohen's Kappa	Inter-observer agreement (%)	Confidence
Femur				
Femur all		0.877	93.3	3.95 ± 0.22
Lateral	anterior	0.857	90	3.95 ± 0.22
	middle	1.0	100	3.95 ± 0.22
	posterior	0.721	80	3.95 ± 0.22
Medial	anterior	1.0	100	3.95 ± 0.22
	middle	1.0	100	3.95 ± 0.22
	posterior	0.864	90	3.95 ± 0.22
Tibia				
Tibia All poly		1.0	100	3 ± 1.70
Tibia Metal back		0.722	70	2.2 ± 1.81
MB lateral		0.751	80	2.2 ± 1.81
MB medial		0.603	60	2.2 ± 1.81

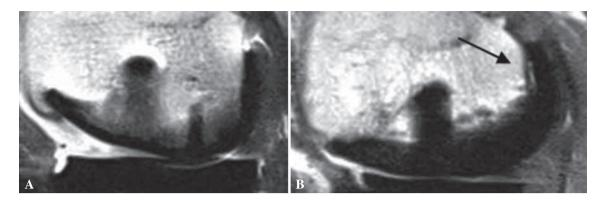

Fig. 2. — Interface at the femoral component : A : No gap, B : Gap < 2 mm (arrow). There were no gaps > 2 mm recorded at the femoral interface.

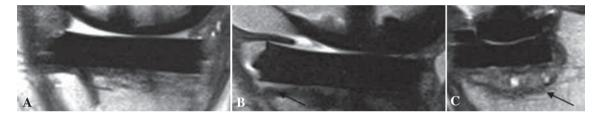

Fig. 3. — Interface at the all-poly tibial component : A : No gap, B : Gap < 2 mm. C. gap > 2 mm.



Fig. 4. — Interface at the metal-back tibial component : A and B : No gap, C : Gap < 2 mm. There were no gaps > 2 mm recorded at the interface of metal-back tibia.

caused by the marking wire. All-poly inlays were easier to assess as metal back inlays resulting in higher inter-observer reliability, inter-observer agreement and confidence levels.

On the femoral side, only 3.3% of all assessed regions were not evaluable due to artifact and 3.3% of the areas showed gaps < 2 mm. There were no areas of larger gaps (Fig. 2).

On the tibial side (Figs. 3 and 4), 20% (all-poly) and 40% (metal back) of the zones were not evaluable due to artifact. In 10% of the regions, there were gaps < 2 mm. In one patient, there was significant osteolysis under the tibia (Fig. 4). The patient

had complained about ongoing pain over the medial side of the proximal tibia. As there was no evidence for infection the implant was changed to TKA in a one-stage procedure. The other findings did not lead to clinical consequences as the knees did not show clinically related problems.

DISCUSSION

The data presented in this study show a good reproducibility of analysis of bone-component interface applying a new score after UKA by means of MRI by high Cohen's Kappa for the interobserver reliability. Zirconium facilitated the analysis of femoral components and a high percentage of interface zones at the femur were evaluable.

Tibial implants caused more artefacts, which made application of the score more difficult. Especially with metal-back implants, there was lower inter-observer agreement and confidence of evaluation, but inter-observer reliability in terms of Cohen's Kappas was still satisfactory.

As described earlier there are some limitations to MRI studies like these (10,11). As the patients included do not represent a specific cohort, findings in terms of gaps or osteolyses at the interface might not be representative. Group size is an issue of this pilot study, but since MRI is an expensive examination and given the fact that this is a pilot study to report on MRI following UKA, patient numbers seem to be sufficient to work on the hypotheses as aroused in the introduction. The presented data was obtained from the pilot series of MRI after joint arthroplasty. It might reflect some of the learning curve of establishing the MR technique at the authors' center.

The study was conducted with zirconium femoral components, which are known to facilitate MR imaging due to a lower magnetic moment of this alloy (23,24). CoCr components may interfere with MRI to some extent (10), but newer MRI protocols seem to be promising with better imaging even of CoCr components (5,9).

It is hard to relate findings in terms of gaps or osteolyses at the interface to the clinical problem. In the presented series, some gaps at the interface were found in knees that were clinically unremarkable. Moreover, it is hard to declare a component being loose, based on the findings made by application of the new score. In one case the finding of significant osteolysis at the tibial interface led to revision of the implant to TKA. Thus, MRI findings may facilitate the complex diagnosis of loosening and possible life changing consequences. MRI might especially help in the first two years after TKA, when bone scans are often non-diagnostic (6,13). However, till now it is also not clear how far bone scans could be useful in the diagnosis of loosening after UKA implantation, as most studies evaluating this problem refer to TKA.

A number of applications for MRI after TKA have been described and special MRI protocols are available on most commercial MRI units (29). Publications in this field are still scarce, but indications and understanding of images are evolving. (18,23,30).

MRI could be a useful device for evaluation of patients with painful UKA and suspicions for component loosening. Our data present a reproducible analysis of component-bone interface with a new scoring method that can be done without exposing the patient to radiation. It might add important information for assessment of suspected loosening of a UKA.

CONCLUSION

MRI performed with a special protocol allows good reproducibility of analysis of implant-bone interface after UKA with femoral components made of zirconium applying a new score method. Artefacts hardly interfered with evaluation of the component-bone interface at the femur but were more of an issue at the tibial interface. MRI tailored to reduce metallic artefacts may be helpful in the diagnosis of loosening after UKA.

REFERENCES

- **1. Argenson JN, Chevrol-Benkeddache Y, Aubaniac JM.** Modern unicompartmental knee arthroplasty with cement : a three to ten-year follow-up study. *J Bone Joint Surg Am* 2002 ; 84-A : 2235-2239.
- 2. Argenson JN, Parratte S, Bertani A *et al.* Long-term results with a lateral unicondylar replacement. *Clin Orthop Relat Res* 2008; 466 : 2686-2693.
- **3.** Ashraf T, Newman JH, Evans RL *et al.* Lateral unicompartmental knee replacement survivorship and clinical experience over 21 years. *J Bone Joint Surg Br* 2002; 84: 1126-1130.
- 4. Cartier P, Sanouiller JL, Grelsamer RP. Unicompartmental knee arthroplasty surgery. 10-year minimum follow-up period. *J Arthroplasty* 1996; 11: 782-788.
- 5. Chen CA, Chen W, Goodman SB *et al.* New MR imaging methods for metallic implants in the knee: artifact correction and clinical impact. *JMRI* 2011; 33: 1121-1127.
- **6. Duus BR, Boeckstyns M, Kjaer L** *et al.* Radionuclide scanning after total knee replacement : correlation with pain and radiolucent lines. A prospective study. *Invest Radiol* 1987; 22 : 891-894.

- **7. Engh GA.** Orthopaedic crossfire can we justify unicondylar arthroplasty as a temporizing procedure ? in the affirmative. *J Arthroplasty* 2002 ; 17 : 54-55.
- 8. Gunther T, Murray D, Miller R. Lateral unicompartmental knee arthroplasty with Oxford meniscal knee. *The Knee* 1996 ; 3 : 33-39.
- **9. Hayter CL, Koff MF, Shah P et al.** MRI after arthroplasty : comparison of MAVRIC and conventional fast spin-echo techniques. *AJR Am J Roentgenol* 2011; 197: W405-411.
- Heyse TJ, Chong le R, Davis J et al. MRI analysis of the component-bone interface after TKA. *The Knee* 2012; 19: 290-294.
- **11. Heyse TJ, Figiel J, Hahnlein U** *et al.* MRI after unicondylar knee arthroplasty : rotational alignment of components. *Archives of orthopaedic and trauma surgery* 2013 ; 133 : 1579-1586.
- **12. Heyse TJ, Figiel J, Hahnlein U** *et al.* MRI after unicondylar knee arthroplasty : the preserved compartments. *The Knee* 2012 ; 19 : 923-926.
- Kantor SG, Schneider R, Insall JN et al. Radionuclide imaging of asymptomatic versus symptomatic total knee arthroplasties. *Clin Orthop Relat Res* 1990: 118-123.
- Knutson K, Lindstrand A, Lidgren L. Survival of knee arthroplasties. A nation-wide multicentre investigation of 8000 cases. J Bone Joint Surg Br 1986; 68: 795-803.
- **15. Koskinen E, Paavolainen P, Eskelinen A** *et al.* Unicondylar knee replacement for primary osteoarthritis : a prospective follow-up study of 1,819 patients from the Finnish Arthroplasty Register. *Acta Orthop* 2007; 78 : 128-135.
- **16. Lewold S, Robertsson O, Knutson K** *et al.* Revision of unicompartmental knee arthroplasty : outcome in 1,135 cases from the Swedish Knee Arthroplasty study. *Acta Orthop Scand* 1998 ; 69 : 469-474.
- **17. Marmor L.** Lateral compartment arthroplasty of the knee. *Clin Orthop Relat Res* 1984 : 115-121.
- Mosher TJ, Davis CM 3rd. Magnetic resonance imaging to evaluate osteolysis around total knee arthroplasty. *J Arthroplasty* 2006; 21: 460-463.
- **19. O'Rourke MR, Gardner JJ, Callaghan JJ** *et al.* The John Insall Award : unicompartmental knee replacement :

a minimum twenty-one-year followup, end-result study. *Clin Orthop Relat Res* 2005 ; 440 : 27-37.

- **20. Ohdera T, Tokunaga J, Kobayashi A.** Unicompartmental knee arthroplasty for lateral gonarthrosis : midterm results. *J Arthroplasty* 2001 ; 16 : 196-200.
- **21. Parratte S, Argenson JN, Dumas J, et al.** Unicompartmental knee arthroplasty for avascular osteonecrosis. *Clin Orthop Relat Res* 2007; 464 : 37-42.
- **22. Pennington DW, Swienckowski JJ, Lutes WB** *et al.* Lateral unicompartmental knee arthroplasty : survivorship and technical considerations at an average follow-up of 12.4 years. *J Arthroplasty* 2006 ; 21 : 13-17.
- **23.** Potter HG, Foo LF. Magnetic resonance imaging of joint arthroplasty. *Orthop Clin North Am* 2006; 37: 361-373, vi-vii.
- 24. Raphael B, Haims AH, Wu JS et al. MRI comparison of periprosthetic structures around zirconium knee prostheses and cobalt chrome prostheses. AJR 2006; 186: 1771-1777.
- 25. Robertsson O, Knutson K, Lewold S et al. The routine of surgical management reduces failure after unicompartmental knee arthroplasty. J Bone Joint Surg Br 2001; 83: 45-49.
- **26. Rougraff BT, Heck DA, Gibson AE.** A comparison of tricompartmental and unicompartmental arthroplasty for the treatment of gonarthrosis. *Clin Orthop Relat Res* 1991 : 157-164.
- **27.** Sah AP, Scott RD. Lateral unicompartmental knee arthroplasty through a medial approach. Study with an average five-year follow-up. *J Bone Joint Surg Am* 2007; 89: 1948-1954.
- **28.** Sculco TP. Orthopaedic crossfire can we justify unicondylar arthroplasty as a temporizing procedure ? in opposition. J Arthroplasty 2002; 17: 56-58.
- **29. Sofka CM, Potter HG, Figgie M** *et al.* Magnetic resonance imaging of total knee arthroplasty. *Clin Orthop Relat Res* 2003 : 129-135.
- 30. Vessely MB, Frick MA, Oakes D et al. Magnetic resonance imaging with metal suppression for evaluation of periprosthetic osteolysis after total knee arthroplasty. J Arthroplasty 2006; 21: 826-831.